

WORLD JOURNAL OF PHARMACEUTICAL AND MEDICAL RESEARCH

www.wjpmr.com

SJIF Impact Factor: 5.922

Case Report
ISSN 2455-3301

WJPMR

CHORIOCARCINOMA REVEALED BY VAGINAL AND PULMONARY METASTASIS: A CASE REPORT

*Abdelali Kallali, Oumaima Sarhdaoui S. Boujida, N. Zeraidi, A. Lakhdar and A. Baidada

Gynaecology-Obstetrics and Endoscopy Department, Maternity SOUISSI, University Hospital Center IBN SINA, University Mohammed V, Rabat, Morocco.

*Corresponding Author: Abdelali Kallali

Gynaecology-Obstetrics and Endoscopy Department, Maternity SOUISSI, University Hospital Center IBN SINA, University Mohammed V, Rabat, Morocco.

Article Received on 07/05/2021

Article Revised on 27/05/2021

Article Accepted on 17/06/2021

ITRODUCTION

choriocarcinoma is a rare malignant tumor with high metastatic potential, which fits into an entity called gestational trophoblastic diseases; These include benign entities called hydatidiform moles, complete or partial and which are not rumors and malignant entities called Gestational Trophoblastic Neoplasia, which include, among others, choriocarcinomas. We will report the case of a choriocarcinoma revealed by vaginal and pulmonary metastasis.

CLINICAL CASE

39 years old, presented for 3 months post coital metrorrhagia, of low abundance, associated with intermittent pelvic pain, without urinary or digestive signs, complicated by progressive dyspnea on exertion, hemoptysis, and chest pain. the whole evolving in an apyretic context. Furthermore, the patient reports moderate abundance of menometrorrhagia 10 months after a vaginal delivery.

The clinical examination finds an alteration of the general condition with anorexia and a weight loss of 20 kg in 8 months, slightly discolored conjunctiva, supple and insensitive abdomen, the speculum examination finds a budding tumor at the level of the external opening of the cervix, bleeding on contact, measuring 2cm / 2cm. (figure 1).

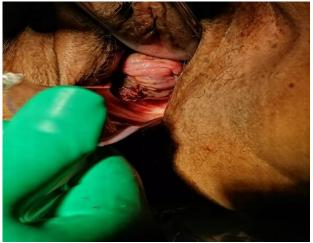

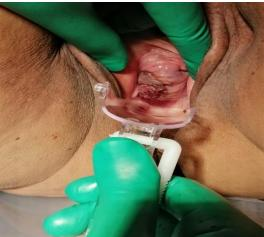

Figure 1: Vaginal Tumor During Speculum Examination.

Digital rectal examination is normal. pulmonary auscultation shows a pulmonary condensation syndrome with abolition of vesicular murmur, and reduction of vocal vibrations.

Histopathological examination returning in favor of a trophoblastic tumor.

Chest x-ray revealed bilateral interstitial syndrome with reticulomicronodular opacities. figure 2.

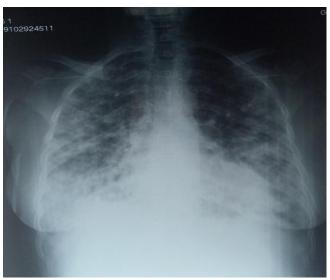

Figure 2: Bilateral interstitial syndrome on chest x-ray

In view of these results, a BHcg assay was requested, which came back strongly positive at $380,\!000$ mIU / ml.

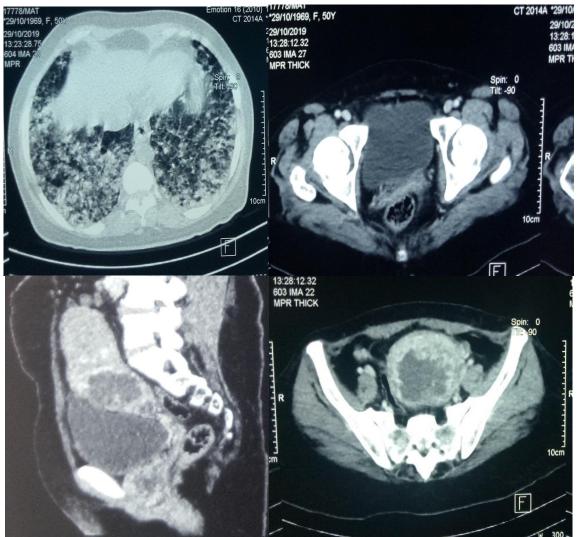

Figure 3: Thoraco-abdominal CT: subpleural nodules, bilateral micronodules, globular uterus closing cystic formations.

The thoraco-abdominal CT shows sub-pleural nodules and bilateral micronodules, heterogeneous globular uterus containing cystic images, infiltrating the myometer, with a heterogeneous cystic image at the vaginal level. figure 3 our patient received multiple chemotherapy according to the EMA-CO protocol (etoposide, methotrexate, actinomycin D, cyclophosphamide, vincristine [Oncovin]) with good clinical and biological evolution.

DISCUSSION

Gestational choriocarcinoma is a malignant tumor of the villous trophoblast, without placental villi and molar vesicle.

The frequency of choriocarcinoma is high in Asia, Africa and Latin America, ranging from 23 to 335 per 100,000 pregnancies, but rare in North America, Europe and Australia with rates varying between two and seven per 100,000 pregnancies. [2,3]

Choriocarcnoma is discovered in this clinical case in a multipara, at 10 months of a vaginal delivery, on a biopsy of a vaginal tumor, the diagnosis of primary tumor of the cervix was in the foreground.

The telltale signs are persistent unexplained bleeding or re-ascent, stagnation, lack of normalization at 6 months of total serum choriogonadotropin (hCG) levels after evacuation of a hydatidiform mole, persistent unexplained bleeding after spontaneous abortion or an abortion, occasionally bleeding unexplained in the weeks or months following a normal delivery or an ectopic pregnancy.

The most frequent metastatic sites are the lungs (80%), the vagina (30%), the brain (10%), the liver (10%) renal localization is very rare, often concomitant with pulmonary localization which would result from systemic dissemination by arterial emboli following pulmonary involvement.

Pelvic ultrasound often shows an irregular, heterogeneous image, with hyperdense areas and involvement of several tunics without respecting their architecture. Choriocarcinoma is a richly vascularized tumor; pulsed or color Doppler reveals hyper vascularization of the lesion computed tomography is essential for the extension assessment to search for distant metastases. Pelvic magnetic resonance imaging (MRI) is not a first-line test;

Chemotherapy has radically changed the prognosis of these cancers. Survival went from 19% with surgery to almost 90% with chemotherapy.

Chemotherapy has become the treatment of choice for gestational trophoblastic tumors, with the exception of the tumor at the placental implantation site which is chemoresistant and where surgery remains in place.^[3]

The therapeutic efficacy is confirmed by monitoring the level of plasma β -hCG, which drops by half after each treatment.

Surgery has very specific indications depending on the stage of development and the condition of each patient. It remains indicated in the event of peritonitis, uncontrollable bleeding or drug resistance.^[4]

Post-treatment monitoring must be both clinical and paraclinical, essentially based on regular dosing of β -hCGs. effective contraception should be prescribed for at least one year. Any subsequent pregnancy should be considered at risk of developing a gestational trophoblastic tumor and therefore requires an ultrasound as soon as possible. Precovery is defined by normalization of β -hCG levels for three consecutive weeks.

CONCLUSION

A good knowledge of this group of trophoblastic tumors and their affiliation also makes it possible to propose more coherent and adequate therapeutic protocols. Early management of gestational trophoblastic tumors makes it possible to detect low-risk forms, and therefore to have high efficacy with chemotherapy and to avoid resistance. The relative rarity of the condition and the complexity of treatment protocols make it necessary to create reference centers for the establishment of registers and for the consensual treatment of these tumors.^[4]

REFERENCES

- Choriocarcinome placentaire métastatique chez la mère et son nouveau né: à propos d'un cas: Metastatic placental choriocarcinoma to mother and newborn: a case report - ScienceDirect.
- 2. Bracken, Brinton, et Hayashi, «Epidemiology of Hydatidiform Mole and Choriocarcinoma.
- 3. Turan et al., « Results with EMA/CO (Etoposide, Methotrexate, Actinomycin D, Cyclophosphamide, Vincristine) Chemotherapy in Gestational Trophoblastic Neoplasia.
- 4. Xiang et al., « The Role of Hysterectomy in the Therapy of Gestational Trophoblastic Tumor.
- Behtash et al., «Term Delivery Following Successful Treatment of Choriocarcinoma with Brain Metastases, a Case Report and Review of Literature.
- Ngan et al., «Gestational Trophoblastic Neoplasia, FIGO 2000 Staging and Classification », 1 octobre, 2003
- Ngan et al., « Gestational Trophoblastic Neoplasia, FIGO 2000 Staging and Classification », 1 octobre, 2003
- 8. WHO EMRO | Les môles hydatiformes partielles au Maroc : étude épidémiologique et clinique | Volume 18, issue 7 | EMHJ, 2012; 18.
- Behtash et al., «Term Delivery Following Successful Treatment of Choriocarcinoma with

- Brain Metastases, a Case Report and Review of Literature.
- Goldstein et Berkowitz, « Current Management of Gestational Trophoblastic Neoplasia.
- 11. Bracken, Brinton, et Hayashi, «Epidemiology of Hydatidiform Mole and Choriocarcinoma.
- 12. Lurain et al., « Actinomycin D for Methotrexate-Failed Low-Risk Gestational Trophoblastic Neoplasia.
- 13. Behtash, Nadereh, Fariba Behnamfar, Bahareh Hamedi, et Fatemeh Ramezanzadeh. « Term Delivery Following Successful Treatment of Choriocarcinoma with Brain Metastases, a Case.
- 14. Report and Review of Literature ». Archives of Gynecology and Obstetrics, 2009; 279(4): 579-81. https://doi.org/10.1007/s00404-008-0753-x.
- 15. Bracken, M. B., L. A. Brinton, et K. Hayashi. «Epidemiology of Hydatidiform Mole and Choriocarcinoma». Epidemiologic Reviews, 6(1984): 52-75. https://doi.org/10.1093/oxfordjournals.epirev.a036275.
- 16. Choriocarcinome placentaire métastatique chez la mère et son nouveau né: à propos d'un cas: Metastatic placental choriocarcinoma to mother and newborn: a case report ScienceDirect ». Consulté le 8 mai. https://www.sciencedirect.com/science/article/abs/pii/S0221036308714586, 2021.
- 17. Goldstein, Donald Peter, et Ross S. Berkowitz. « Current Management of Gestational Trophoblastic Neoplasia ». Hematology/Oncology Clinics of North America 26, no 1 (février): 111-31. https://doi.org/10.1016/j.hoc.2011.10.007, 2012.
- Lurain, John R., Eloise Chapman-Davis, Anna V. Hoekstra, et Julian C. Schink. « Actinomycin D for Methotrexate-Failed Low-Risk Gestational Trophoblastic Neoplasia ». The Journal of Reproductive Medicine 57, no 7-8 (août), 2012; 283-87.
- 19. Masson, Elsevier. « Choriocarcinome au Sénégal : épidémiologie, pronostic et prévention.
- Ngan, Hys, H. Bender, J. L. Benedet, H. Jones, G. C. Montruccoli, S. Pecorelli, et FIGO Committee on Gynecologic Oncology. « Gestational Trophoblastic Neoplasia, FIGO 2000 Staging and Classification ». International Journal of Gynecology & Obstetrics 83 (1 octobre): 175-77. https://doi.org/10.1016/S0020-7292(03)90120-2, 2003.
- Gestational Trophoblastic Neoplasia, FIGO Staging and Classification ». International Journal of Gynecology & Obstetrics 83 (1 octobre 2003): 175-77. https://doi.org/10.1016/S0020-7292(03) 90120-2, 2000.
- 22. « Sci-Hub | Epidemiology and aetiology of gestational trophoblastic diseases. The Lancet Oncology, 4(11), 670–678 | 10.1016/S1470-2045(03)01245-2 ». Consulté le 14 mai. https://sci-hub.se/https://pubmed.ncbi.nlm. nih.gov/14602247/, 2021.
- 23. https://www.reproductivemedicine.com/search/search.php?zoom_query=The+Evidence-

- Based+Vulvodynia
- +Project+A+national+registry+for+the+study+of+v ulvodynia&zoom_page=198&zoom_per_page=10&zoom_and=0&zoom_sort=0.
- 24. Turan, T., O. Karacay, G. Tulunay, N. Boran, S. Koc, S. Bozok, et M. F. Kose. « Results with EMA/CO (Etoposide, Methotrexate, Actinomycin D, Cyclophosphamide, Vincristine) Chemotherapy in Gestational Trophoblastic Neoplasia ». International Journal of Gynecological Cancer: Official Journal of the International Gynecological Cancer Society 16, no 3 (juin): 1432-38. https://doi.org/10.1111/j.1525-1438.2006.00606.x, 2006
- 25. « WHO EMRO | Les môles hydatiformes partielles au Maroc: étude épidémiologique et clinique | Volume 18, issue 7 | EMHJ volume 18,». Consulté le 8 mai 2021. http://www.emro.who.int/emhj-volume-18-2012/issue-7/article-13.html, 2012.
- 26. Xiang, Y., X. Yang, J. Du, et H. Song. « The Role of Hysterectomy in the Therapy of Gestational Trophoblastic Tumor ». Chinese Medical Sciences Journal = Chung-Kuo I Hsueh K'o Hsueh Tsa Chih, 2000; 15(1): 45-48.