WORLD JOURNAL OF PHARMACEUTICAL AND MEDICAL RESEARCH

<u>www.wjpmr.com</u>

SJIF Impact Factor: 5.922

<u>Review Article</u> ISSN 2455-3301 WJPMR

COVID 19 -X-RAYS, CT, ULTRASOUND AND PET/CT - A REVIEW

^{*1}Dr. Beth Vettiyil MD, ²Adam Thomas MD FRCP, ³Anish Mitra MD MPH, ⁴James Vincent Cortez MD and ⁵Angel Serah BASc EIT PEO

¹Chair of Radiology, Centra Hospital, Farmville, Virginia United States of America.
²Critical Care Fellow University of British Columbia, Canada.
³Critical Care Physician Surrey Memorial Hospital UBC Division of Critical Care Canada.
⁴Radiologist Laredo, Texas United States of America.
⁵Computer Engineering, University of Toronto, Canada.

*Corresponding Author: Dr. Beth Vettiyil MD

Chair of Radiology, Centra Hospital, Farmville, Virginia United States of America.

Article Received on 26/07/2020

Article Revised on 16/08/2020

Article Accepted on 06/09/2020

INTRODUCTION

COVID-19 or Coronavirus disease 2019 is a pandemic that has now spread across the world. It has infected millions of people with 25 million cases tested positive and 855, 000 deaths worldwide as of September 1, 2020.^[1] This virus was first brought to attention when a cluster of pneumonias of unknown etiology started popping up in Wuhan, Hubei Province, China towards the end of 2019.^[2] A new coronavirus was identified and named severe acute respiratory coronavirus 2 (SARS – COV- 2) by the International Committee on Taxonomy of Viruses (ICTV) in February 2020. (2) The World Health Organization declared COVID-19 a Public Health Emergency of International Concern on January 31, 2020 and a Pandemic on March 11, 2020.^[3] As of September 1, 2020, COVID-19 has spread to 212 countries and territories spanning 6 continents.^[4]

KEYWORDS: COVID-19, Coronavirus, Pandemic, X rays, CT, Ultrasound, PET/CT, Pneumonia.

CLINICAL PRESENTATION

COVID-19 has a very wide range of clinical presentation, ranging from asymptomatic or paucisymptomatic patients to patients requiring ventilator support.^[5] Most common symptoms are cough, shortness of breath, fever, hypoxia and hypotension.^[6] Paucisymptomatic patients can also present with ageusia or anosmia in as much as 1/5 of cases.^[7] COVID-19 has been shown to cause a high inflammatory burden resulting in vascular inflammation, myocarditis and cardiac arrythmias.^[8] Patients who are older than 65 years, male gender and those with underlying chronic illnesses are found to have a worse outcome with COVID-19.^[9]

Diagnosis

COVID-19 is mainly diagnosed at this time by using reverse transcriptase polymerase chain reaction (RT-PCR) using nasopharyngeal swab, oropharyngeal swab, mid-nasal turbinate swab or anterior nares specimen. Lower respiratory tract aspirate or bronchoalveolar lavage may be obtained in patients receiving invasive mechanical ventilation.^[10] Serological tests to detect antibodies such as IgG and IgM in the serum of infected and recovered patients are also developed. The sensitivity for the rapid IgM-IgG Combined Antibody test for COVID-19 has a sensitivity of 88.66% and a specificity of 90.63%.^[11]

Imaging has also been found to have a high sensitivity to diagnose COVID-19. A study of 1041 patients in China comparing Chest CT with RT-PCR suggest that Chest CT may be used for detection of cases in endemic areas. Chest CT has a sensitivity of 97% and specificity of 25% for COVID-19.^[12] The main deterrent to using CT as a screening tool for COVID-19 is the increased radiation exposure.^[13]

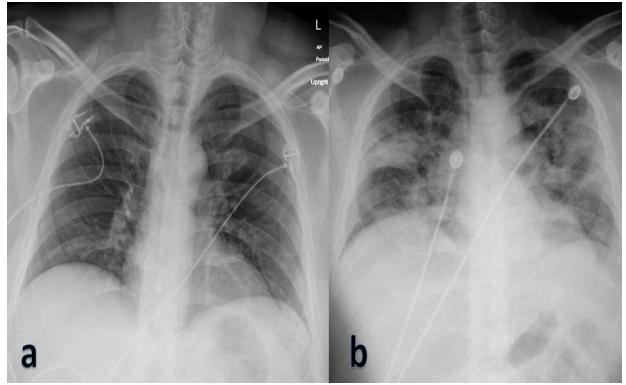

Figure 1: a. Chest X ray of a 60year old male COVID-19 patient on day 0 showing clear lungs. b. Chest X ray of the same patient on day 11 showing bilateral infiltrates.

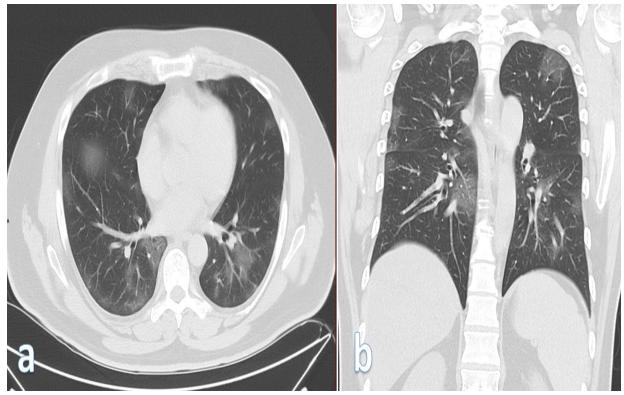

Figure 2: a, b. Axial and coronal Chest CT images of a 72year old male COVID-19 patient demonstrating ground-glass opacities.

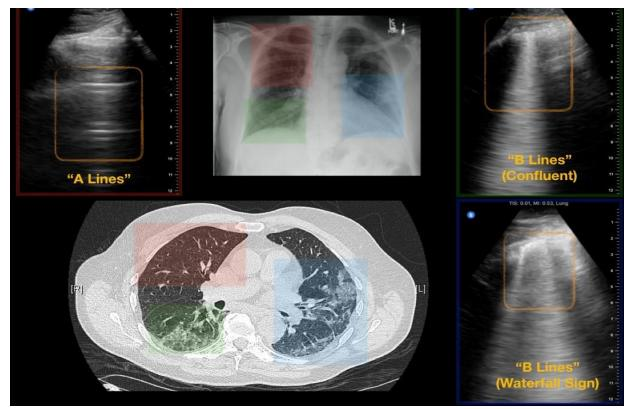

Figure 3: 56year old COVID-19 female patient. Day 10 since symptom onset. Lung ultrasound shows discrete and confluent "B-Lines", Consolidation and Pleural thickening. CXR shows bilateral opacification and CT scan shows ground-glass opacities.

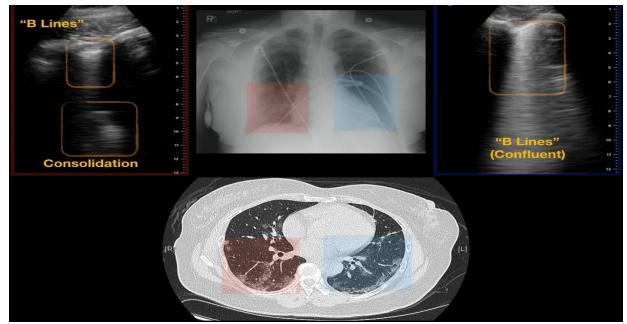

Figure 4: 69year old male COVID-19 patient. Day 12 of symptom onset. Lung ultrasound shows; "A-lines", confluent "B-lines", "waterfall sign. CXR shows peripheral opacification. CT chest shows ground-glass opacities and early consolidation.

Imaging Findings

Chest X rays

COVID-19 has a very varied appearance on plain radiographs, ranging from normal appearance to multilobar involvement. Different patients also show different rates on progression on chest X rays (Figure 1).^[14,15,16] The common features on plain radiographs of the chest include parenchymal abnormalities with a peripheral distribution. Ground-glass opacities (GGO) and patchy consolidation are also seen. Majority of the lesions are found in the lower lung zones.^[17] Chest X rays have been found to be quite insensitive in mild or

early COVID-19 infection.^[18] However as recently seen in New York City, where patients were told to quarantine at home unless very sick, the chest X rays were often abnormal at presentation. The Fleishner Society Consensus statement totes the utility of chest X rays in assessing disease progression and alternate diagnosis such as bacterial super-infection, pneumothorax and pleural effusion.^[19]

CT scans

CT findings in COVID-19 are also very varied, ranging from normal CT appearance to multilobar disease.^[16] Common findings include Ground-glass opacities (GGO) (Figure 2), multilobar involvement, peripheral distribution of disease, opacities with a rounded morphology and crazy paving.^[16,17,20] Chung et al. conclude that more findings of extensive GGO than consolidation on chest CTs in the first week of illness is highly suspicious for COVID-19.^[1] Lung involvement gradually increased to consolidation up to 2 weeks after disease onset.^[22] GGO with small areas of consolidation may suggest an organizing pneumonia pattern of lung injury.^[23]

Pan et al. describe 4 stages of lung involvement on CT. Stage 1 (0-4 days): Ground-glass opacities (GGO) Stage 2 (5-8 days): Increased crazy paving patterns Stage 3 (9-13 days): Consolidation Stage 4 (>= 14 days) – Gradual resolution of consolidation without crazy paving pattern.^[24]

Other CT findings include pleural thickening, and less commonly pleural effusion.^[22] Bronchiectasis and bronchial thickening are also reported.^[25,26,27] Vascular enlargement described as dilatation of pulmonary vessels around and within lung lesions have also been described.^[28] CT is also useful to evaluate acute heart failure from COVID-19 myocardial injury.^[29]

Ultrasound

Lung ultrasound has also been used to evaluate COVID-19 pneumonia. (Figure 3, 4) The findings on ultrasound include pleural thickening, subpleural consolidation (also known as skip lesions) and multi-focal B lines.^[30] A study on 20 COVID-19 patients showed pleural thickening, B lines and consolidation in the disease phase and A lines in the recovery phase.^[31] The multinational consensus statement from the Fleishner Society reports that ultrasound is a potential triage and diagnostic tool for COVI-19, but there is limited evidence at this time and also infection control issues.^[19]

PEI/CT

COVID 19 patients demonstrate intense Fluorodeoxyglucose (FDG) uptake in the lungs on PET/CT corresponding to Ground-glass opacities or consolidation seen on the low dose CT without contrast.^[30,31] FDG PET/CT has been shown to help diagnose COVID-19 in asymptomatic patients.^[30]

Imaging differentials

The main differentials diagnosis that a radiologist needs to differentiate COVID-19 from are other viral pneumonias and community acquired pneumonias.

A blinded study comparing 219 patients with COVID-19 pneumonia (confirmed by RT-PCR) and 205 patients with viral pneumonia (confirmed by positive Respiratory Pathogen Panel for viral pneumonia) showed that radiologists were able to differentiate them with high specificity but only moderate sensitivity. Compared to viral pneumonia, COVID-19 pneumonia is more likely to have a peripheral distribution, Ground-glass opacities (GGO), fine reticular opacities and vascular thickening, but less likely to have central plus peripheral distribution, pleural effusion and lymphadenopathy.^[32]

Artificial intelligence was found to be useful in differentiating community acquired pneumonia from COVID-19 in a study consisting of 4356 Chest CT exams from 3322 patients in Hubei Province, China.^[33]

Treatment

Most of the current treatment for COVID-19 is supportive including mechanical ventilation and extracorporeal membrane oxygenation (ECMO).^[34]

Trials with antimalarial drugs such as chloroquine and hydroxychloroquine are being studied.^[34] Trials with antiviral drugs such as Remdisivir are also being done.^[35]

Vaccine development is also underway with identification of potential vaccine targets on the COVID-19 virus.^[36]

Prognosis

Patients older than 60 years and those with underlying chronic health conditions such as heart disease, cancer, hypertension, diabetes mellitus and chronic lung disease are found to be at greater risk of severe disease. Children are found to have milder disease with a very small proportion developing severe disease.^[37] Crude fatality rate has been higher in male compared to females (4.7% versus 2.8%).^[37] The mortality rate from COVID-19 is reported to be 3.6 %.^[38]

REFERENCES

- 1. https://www.worldometers.info/coronavirus/ Accessed on September 1, 2020.
- Yang, P., Wang, X. COVID-19: a new challenge for human beings. Cell Mol Immunol, 2020. https://doi.org/10.1038/s41423-020-0407-x.
- https://www.who.int/emergencies/diseases/novelcoronavirus-2019/events-as-they-happen Accessed on September 1, 2020.
- https://www.cdc.gov/coronavirus/2019-ncov/casesupdates/world-map.html. Accessed on September 1, 2020.
- 5. Wang, C. et al. Preprint at medRxiv https://doi.org/10.1101/2020.03.03.20030593, 2020.

- Bhatraju PK, Ghassemieh BJ, Nichols M, et al. Covid-19 in critically ill patients in the Seattle region—case series. N Engl J Med, 2020. [Epub ahead of print.] doi:10.1056/NEJMoa2004500. pmid:32227758.
- Vaira LA1, Salzano G2, Deiana G3, De Riu G1. Anosmia and ageusia: common findings in COVID-19 patients. Laryngoscope, 2020 Apr 1. doi: 10.1002/lary.28692.
- Madjid M, Safavi-Naeini P, Solomon SD, Vardeny O. Potential effects of coronaviruses on the cardiovascular system: a review. JAMA Cardiol, 2020. [Epub ahead of print.] doi:10.1001/jamacardio.2020.1286. pmid:32219363.
- Yang X, Yu Y, Xu J, et al. Clinical course and outcomes of critically ill patients with SARS-CoV-2 pneumonia in Wuhan, China: a single-centered, retrospective, observational study. Lancet Respir Med, 2020; S2213-2600(20)30079-5. [Epub ahead of print.] doi:10.1016/S2213-2600(20)30079-5. pmid:32105632.
- https://www.cdc.gov/coronavirus/2019ncov/lab/guidelines-clinical-specimens.html Published March 24, 2020. Accessed September 1, 2020.
- Z. Li, Y. Yi, X. Luo, N. Xiong, Y. Liu, S. Li, et al. Development and clinical application of a rapid IgM-IgG combined antibody test for SARS-CoV-2 infection diagnosis J Med Virol (2020 Feb 27), 10.1002/jmv.25727
- Ai T1, Yang Z1, Hou H et al. Correlation of Chest CT and RT-PCR Testing in Coronavirus Disease 2019 (COVID-19) in China: A Report of 1014 Cases. Radiology, 2020 Feb 26; 200642. doi: 10.1148/radiol.2020200642.
- Miglioretti D.L., Smith-Bindman R. Overuse of computed tomography and associated risks. Am Fam Physician, 2011; 83(11): 1252–1254.
- Tapé C1, Byrd KM2, Aung S et al. COVID-19 in a Patient Presenting with Syncope and a Normal Chest X-ray. R I Med J (2013), 2020 Mar 26; 103(3): 50-51.
- Zhang X1, Cai H1, Hu J et al. Epidemiological, clinical characteristics of cases of SARS-CoV-2 infection with abnormal imaging findings. Int J Infect Dis. 2020 Mar 20. pii: S1201-9712(20)30172-7. doi: 10.1016/j.ijid.2020.03.040.
- Chung M, Bernheim A, Mei X, Zhang N, Huang M, Zeng X, et al. CT Imaging Features of 2019 Novel Coronavirus (2019-nCoV). Radiology 2020: 200230.
- Yoon SH, et al. Chest Radiographic and CT Findings of the 2019 Novel Coronavirus Disease (COVID-19): Analysis of Nine Patients Treated in Korea. Korean J Radiol, 2020 Apr; 21(4): 494-500.
- Wong HYF, Lam HYS, Fong AH, Leung ST, Chin TW, Lo CSY, Lui MM, Lee JCY, Chiu KW, Chung T, Lee EYP, Wan EYF, Hung FNI, Lam TPW, Kuo M, Ng MY. Frequency and Distribution of Chest Radiographic Findings in COVID-19 Positive

Patients. Radiology, 2020; 201160. doi: 10.1148/radio1.2020201160.

- Rubin GD1, Haramati LB1, Kanne JP et al. The Role of Chest Imaging in Patient Management during the COVID-19 Pandemic: A Multinational Consensus Statement from the Fleischner Society. Radiology, 2020 Apr 7; 201365. doi: 10.1148/radiol.2020201365.
- Zhou S1, Wang Y1, Zhu T1, Xia L. CT Features of Coronavirus Disease 2019 (COVID-19) Pneumonia in 62 Patients in Wuhan, China. AJR Am J Roentgenol, 2020 Mar 5; 1-8. doi: 10.2214/AJR.20.22975.
- Cheng Z1, Lu Y1, Cao Q et al. Clinical Features and Chest CT Manifestations of Coronavirus Disease 2019 (COVID-19) in a Single-Center Study in Shanghai, China. AJR Am J Roentgenol, 2020 Mar 14; 1-6. doi: 10.2214/AJR.20.22959.
- Shi H, Han X, Jiang N et al Radiological findings from 81 patients with COVID-19 pneumonia in Wuhan, China: a descriptive study. Lancet Infect Dis. https://doi.org/10.1016/S1473-3099(20)30086-4, 2020.
- 23. Kanne JP Chest CT findings in 2019 novel coronavirus (2019-nCoV) infections from Wuhan, China: key points for the radiologist. Radiology. https://doi.org/10.1148/radiol.2020200241, 2020.
- Pan F1, Ye T1, Sun P et al. Time Course of Lung Changes On Chest CT During Recovery From 2019 Novel Coronavirus (COVID-19) Pneumonia. Radiology. 2020 Feb 13: 200370. doi: 10.1148/radiol.2020200370.
- Fang Y, Zhang H, Xu Y, Xie J, Pang P, Ji W CT manifestations of two cases of 2019 novel coronavirus (2019-nCoV) pneumonia. Radiology. https://doi.org/10.1148/radiol.2020200280, 2020.
- 26. Wu J, Wu X, Zeng W et al Chest CT findings in patients with corona virus disease 2019 and its relationship with clinical features. Invest Radiol. https://doi.org/10.1097/RLI.000000000000670, 2020.
- 27. Kunhua Li JW, Wu F, Guo D, Chen L, Zheng F, Li C (2020) The clinical and chest CT features associated with severe and critical COVID-19 pneumonia. Invest Radiol. https://doi.org/10.1097/RLI.000000000000672
- 28. Xie X, Zhong Z, Zhao W, Zheng C, Wang F, Liu J Chest CT for typical 2019-nCoV pneumonia: relationship to negative RT-PCR testing. Radiology. https://doi.org/10.1148/radiol.2020200343, 2020.
- Driggin E, Madhavan MV, Bikdeli B, Chuich T, Laracy J, Bondi-Zoccai G, Brown TS, Nigoghossian C, Zidar DA, Haythe J, Brodie D, Beckman JA, Kirtane AJ, Stone GW, Krumholz HM, Parikh SA. Cardiovascular Considerations for Patients, Health Care Workers, and Health Systems During the Coronavirus Disease 2019 (COVID-19) Pandemic. J Am Coll Cardiol, 2020. doi: 10.1016/j.jacc.2020.03.031.

- 30. Polverari G, Arena V, Ceci F, Pelosi E, Ianniello A, Poli E, Sandri A, Penna D, 18F-FDG uptake in Asymptomatic SARS-CoV-2 (COVID-19) patient, referred to PET/CT for NonSmall Cells Lung Cancer restaging, Journal of Thoracic Oncology, 2020. doi: https://doi.org/10.1016/ j.jtho.2020.03.022.
- Zou S, Zhu X. FDG PET/CT of COVID-19 [published online ahead of print, 2020 Mar 6]. Radiology, 2020; 200770.
- Bai HX1, Hsieh B1, Xiong Z et al. Performance of radiologists in differentiating COVID-19 from viral pneumonia on chest CT. Radiology, 2020 Mar 10; 200823. doi: 10.1148/radiol.2020200823.
- Li L1, Qin L1, Xu Z et al. Artificial Intelligence Distinguishes COVID-19 from Community Acquired Pneumonia on Chest CT. Radiology, 2020 Mar 19; 200905. doi: 10.1148/radiol.2020200905.
- 34. Fantini J, Scala CD, Chahinian H, Yahi N. Structural and molecular modeling studies reveal a new mechanism of action of chloroquine and hydroxychloroquine against SARS-CoV-2 infection. Int J Antimicrob Agents, 2020 Apr 3; 105960. doi: 10.1016/j.ijantimicag.2020.105960.
- 35. ClinicalTrials.gov [Internet]. Kalil A: National Institute of Allergy and Infectious Diseases (NIAID) 21 Identifier NCT04280705, (US) Feb А Randomized Blinded Multicenter, Adaptive, Controlled Trial of the Safety and Efficacy of Investigational Therapeutics for the Treatment of COVID-19 in Hospitalized Adults. Available from: ClinicalTrials.gov, 2020.
- 36. Ahmed SF1, Quadeer AA1, McKay MR1,2. Preliminary Identification of Potential Vaccine Targets for the COVID-19 Coronavirus (SARS-CoV-2) Based on SARS-CoV Immunological Studies. Viruses, 2020 Feb 25; 12(3). pii: E254. doi: 10.3390/v12030254.
- WHO. Report of the WHO-China Joint Mission on Coronavirus Disease 2019 (COVID-19). Report. World Health Organization (WHO), 2020; 16-24.02.2020.
- Rodrigues, J.C.L. et al. An update on COVID-19 for the radiologist - A British society of Thoracic Imaging statement. Clinical Radiology. https://doi.org/10.1016/j.crad.2020.03.003, 2020.